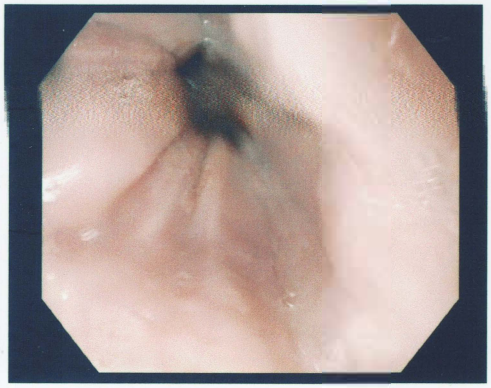
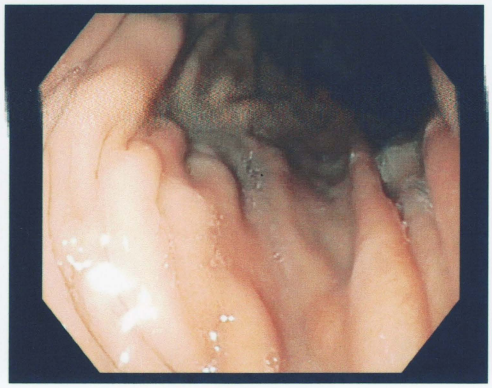
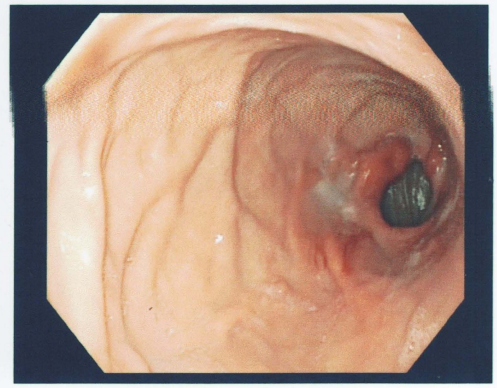
LAB AID LTD

LABAID SPECIALIZED HOSPITAL, CHATTOGRAM
O. R , NIZAM ROAD, PANCHLAISH, CHATTOGRAM
TEL: 2863892-4, 01766662829

Identity No.	OPLSC/25/35917	**Visit Date**	04 March, 2025
Patient Name	MR.M MOHSIN CHOWDHURY	**Age / Sex**	57 / Male
History	N/A	**Instrument**	OLYMPUS CV-190
Referrer	DR.MOHAMMAD MUSTAFIZUR RAHMAN ORTHOPAEDICS AND TRAUMATOLOGY SURGERY		

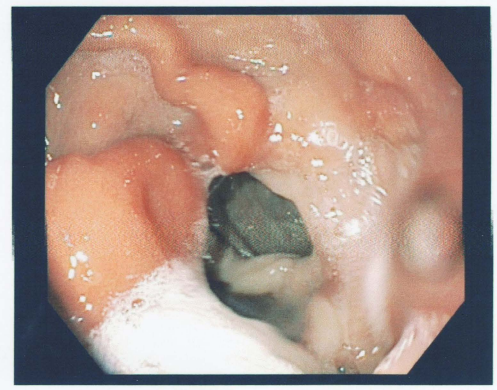
ENDOSCOPIC PROCEDURE REPORT

Procedure : UPPER G. I. TRACT ENDOSCOPY

Indication : N/A

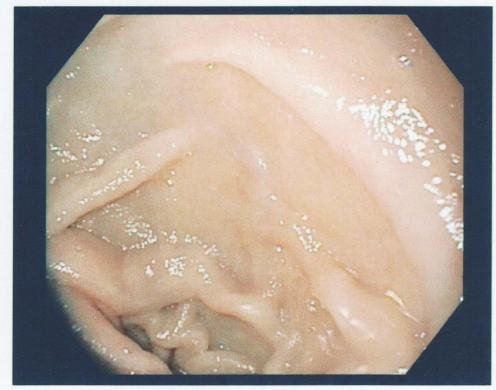
Medication : Xyloken Spray



FINDINGS :

- ***Oesophagus:-***

The mucosa, vascular pattern, lumen and peristalsis appear normal. Both upper and lower oesophageal sphincters are normal in position and function.



- ***Stomach:-***

Resected stomach. There are erosions in the stomal margin and adjacent stomach.

Both afferent and efferent loops were entered and found normal.

- ***Biopsy:-*** Not taken.

COMMENTS :

EROSIONS IN THE MARGIN OF THE GASTRO-ENTEROSTOMY STOMA.



DR.DEBASHIS CHOWDHURY
MBBS,MD (Gastroenterology)
Associate Professor (Ex)
Chattogram Maa - Shihsu Hospital & Medical College

Developed by: T. H. RIYAD | www.bissoft.net | Distributed by: AL-FATAH INTERNATIONAL | Phone: +880-2-9676101 | Fax: +880-2-9676881 | Email: info@alfatah-bd.com